MP Debray

Homme, 42 ans

Douleur épigastrique aiguë, signes de choc
Intoxication éthylo-tabagique









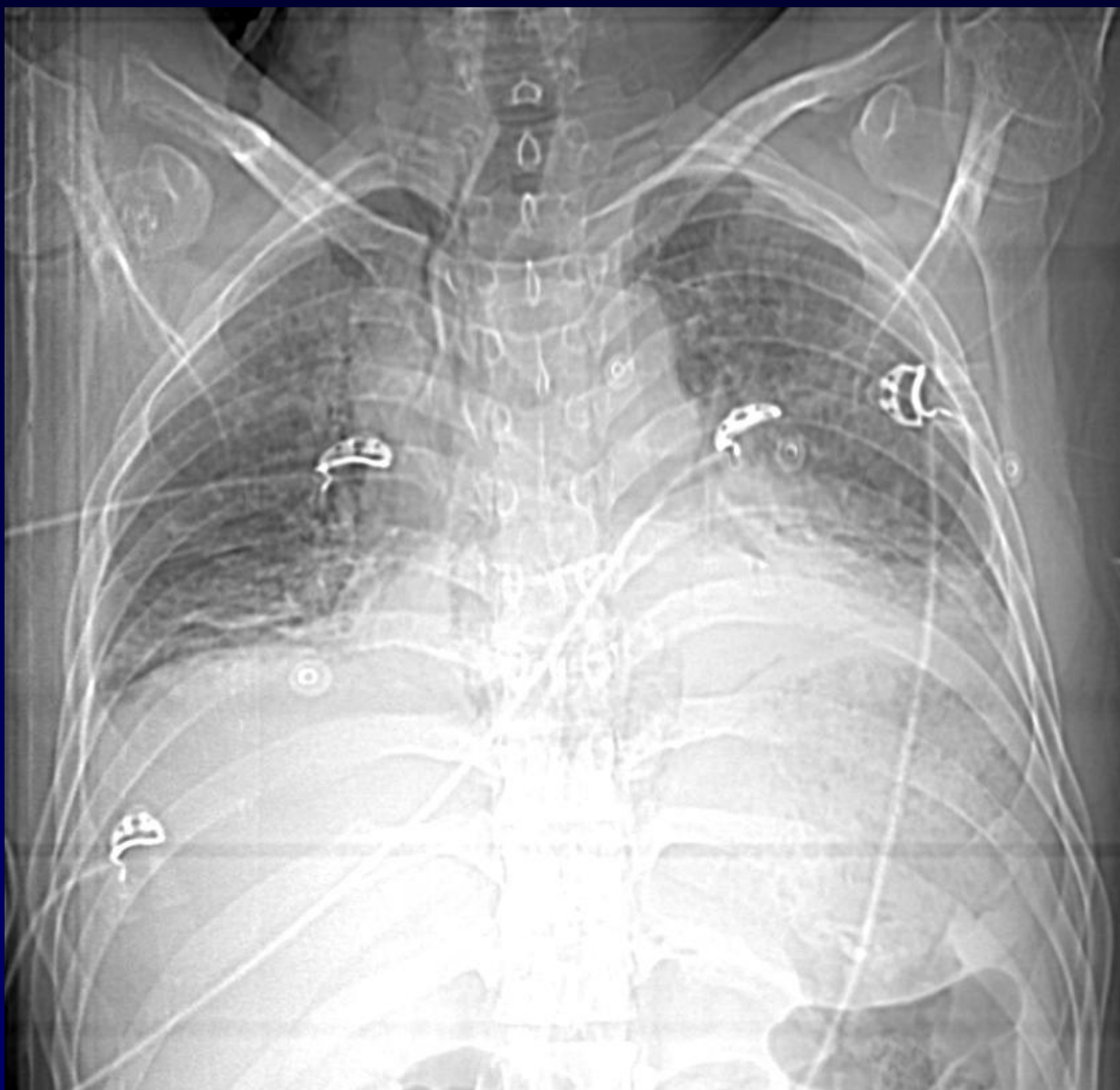

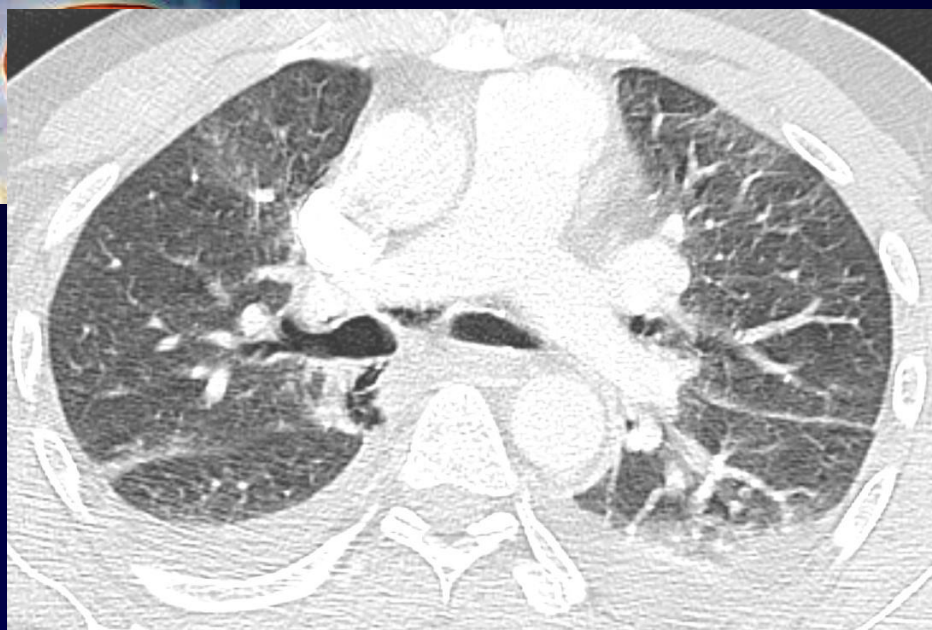

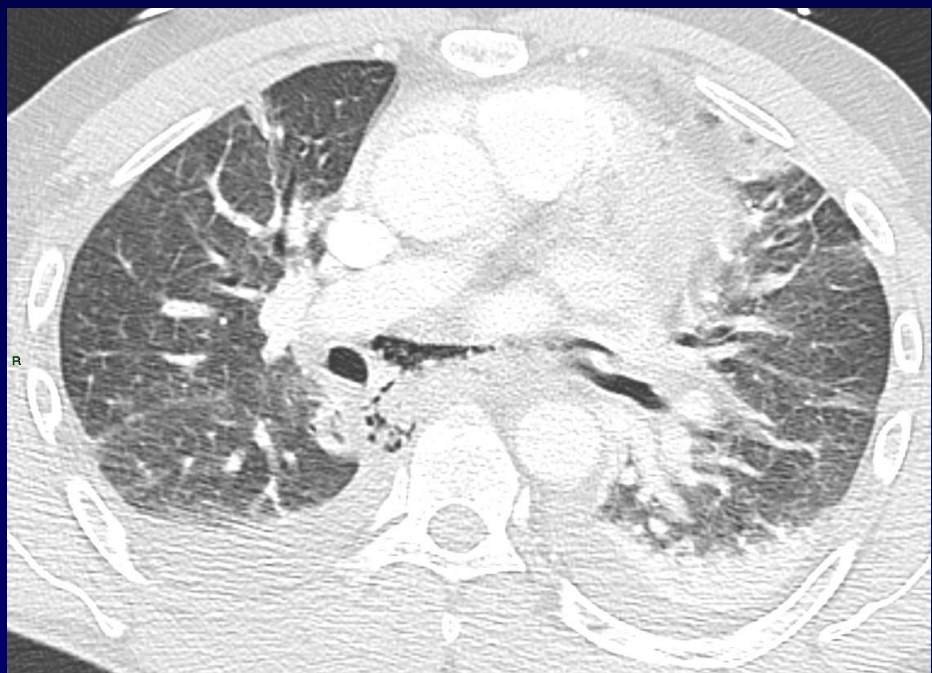

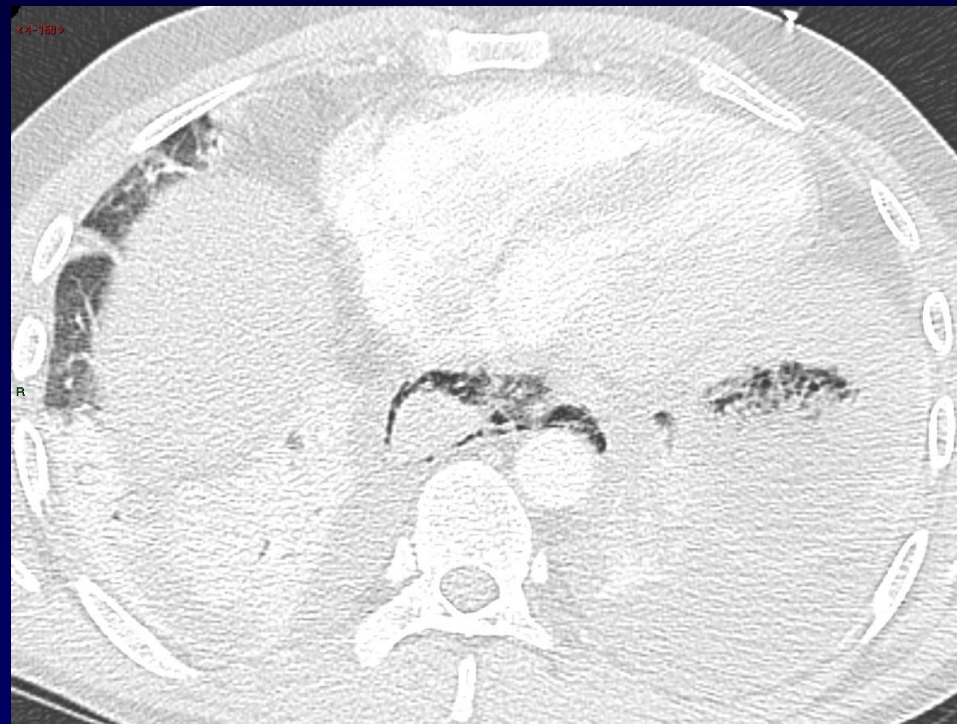

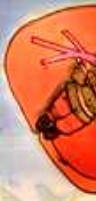

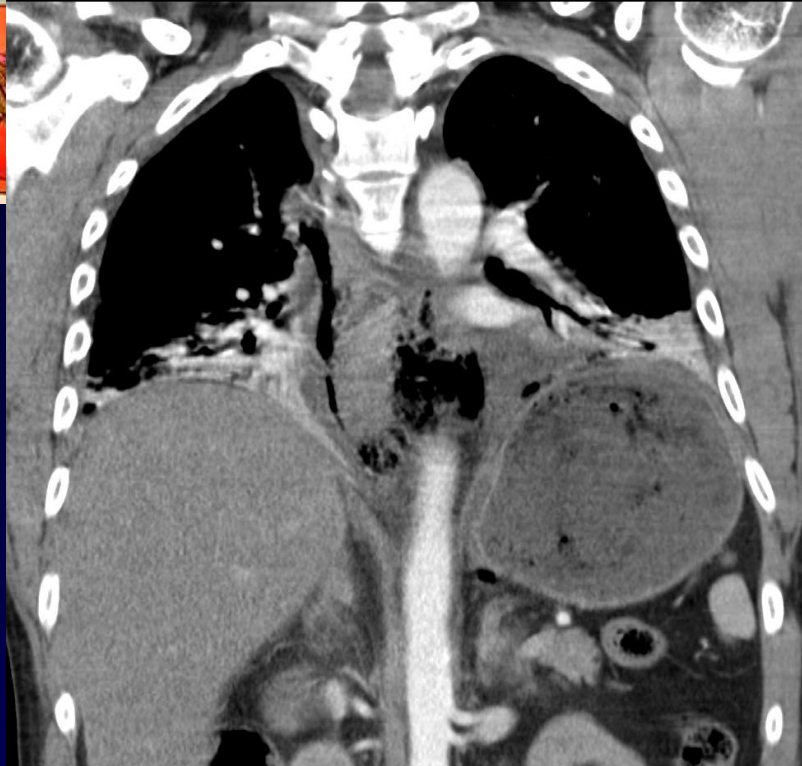

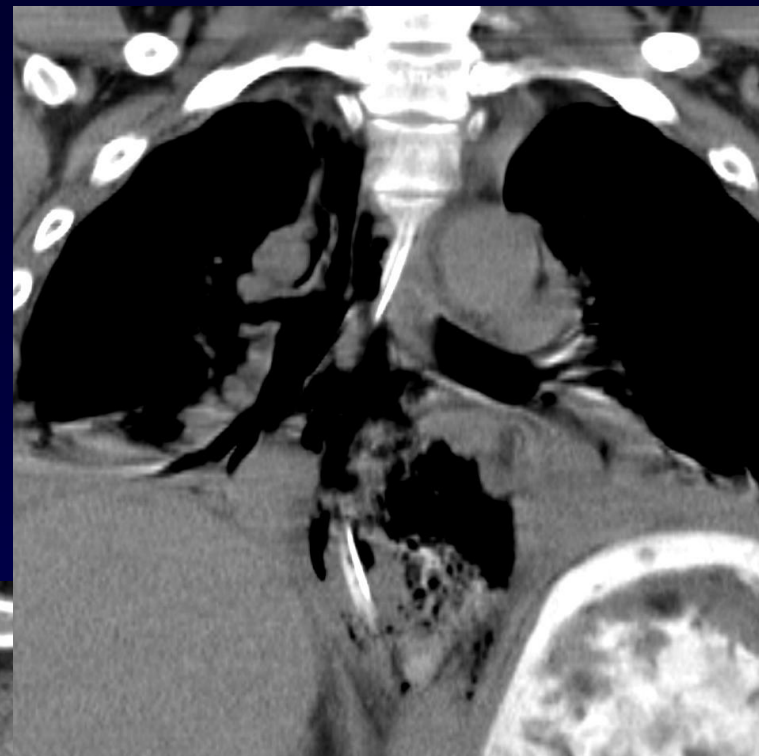

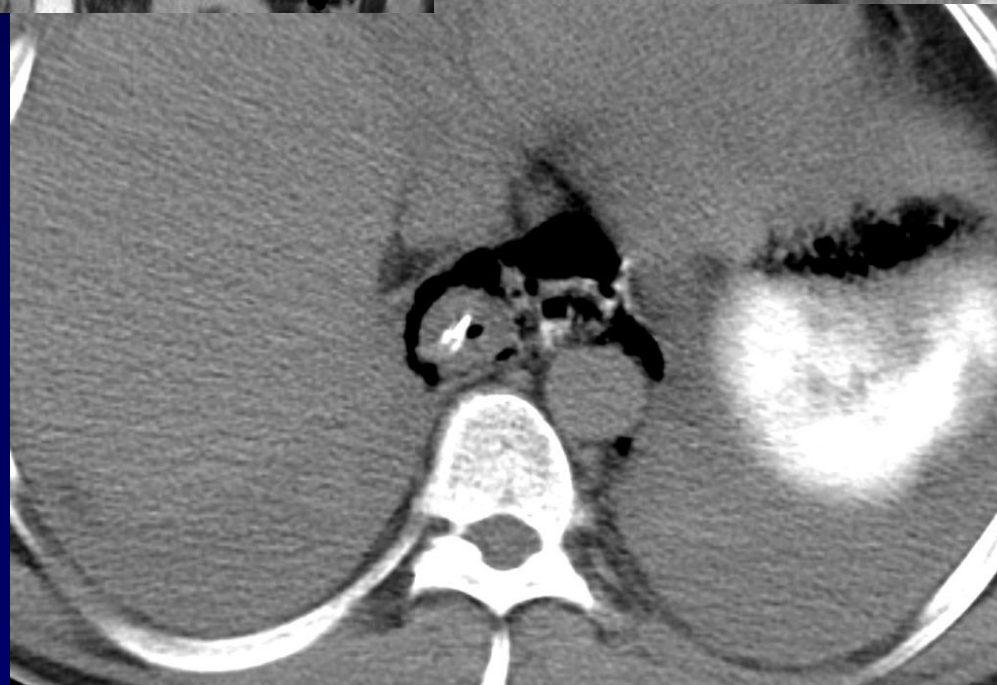

Diagnostic ?



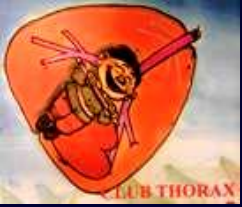

Diagnostic

Syndrome de Boerhave

Rupture du bas œsophage sur efforts de vomissements

Pneumomédiastin

Fuite para-oesophagienne de produit de contraste digestif